## Blood Vessels



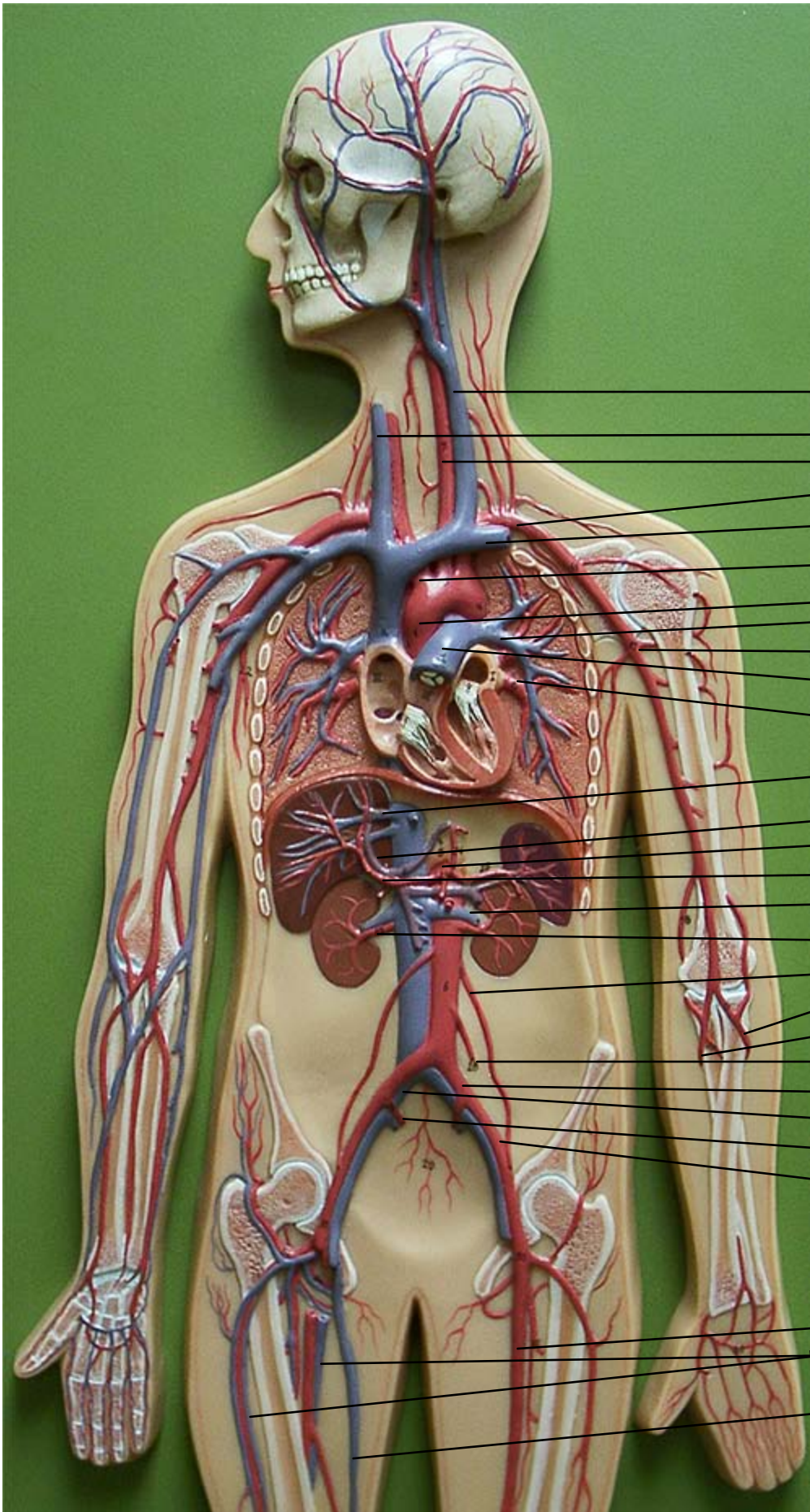

- Left Internal Jugular Vein
- Right Internal Jugular Vein
- Left common carotid artery
- Left Subclavian artery
- Left subclavian vein
- Brachiocephalic artery
- Aorta
- Pulmonary artery
- Left Axillary artery
- Pulmonary trunk
- Pulmonary vein
- Left Brachial artery
- Hepatic vein
- Hepatic portal vein
- Celiac trunk
- Hepatic artery
- Left renal vein
- Right renal artery
- Gonadal artery
- Left radial artery
- Left ulnar artery
- Inferior mesenteric artery
- Left common iliac artery
- Right common iliac vein
- Right internal iliac artery
- Left external iliac artery
- Left Femoral artery
- Right femoral vein
- Great Saphenous vein